

The picture below is the buccal view of which primary molar?



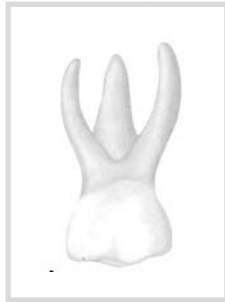

Reproduced with permission from Nelson S, Ash MM; *Wheeler's Dental Anatomy, Physiology, and Occlusion* ed 9, St. Louis, 2010, Saunders.